Emerging Cutaneous Phaeohyphomycosis Caused by Alternaria infectoria



Feohifomicose Cutânea Emergente Causada por Alternaria infectoria

Katarína KIESELOVÁ 21, Tiago GOMES¹, Felicidade SANTIAGO¹, Henrique MARTINHA¹ Acta Med Port 2021 Nov;34(11):774-778 • https://doi.org/10.20344/amp.13496

ABSTRACT

Alternaria species belong to a group of opportunistic fungi that causes skin infection mainly in immunosuppressed patients. The authors describe two clinically distinct cases of cutaneous alternariosis caused by Alternaria infectoria in patients under prolonged corticosteroid treatment. Additionally, a brief review of published cases in portuguese patients is conducted. Keywords: Alternaria: Dermatomicose: Immunocompromised Host; Phaeohyphomycosis

RESUMO

As espécies Alternaria pertencem a um grupo de fungos oportunistas que causam infeções cutâneas, nomeadamente, em doentes imunocomprometidos. Os autores descrevem dois casos clínicos distintos de alternariose cutânea causada por Alternaria infectoria em doentes sob corticoterapia prolongada. Adicionalmente, é também feita uma breve revisão dos casos publicados em doentes portugueses.

Palavras-chave: Alternaria; Dermatomycoses; Feohifomicose; Hospedeiro Imunocomprometido

INTRODUCTION

Phaeohyphomycosis refers to a chronic infectious condition caused by a heterogeneous group of fungal pathogens, known as dematiaceous fungi, characterized by the formation of dark colonies in culture, due to the production of a melanin-like pigment. *Alternaria*, a saprophytic fungus, present in soil, air and on plants, is one of the most frequent causative agent of cutaneous phaeohyphomycosis representing an important emerging pathogen in immunocompromised patients.¹ Most of the cases of cutaneous alternariosis reported in the literature refer to solid organ transplant recipients, with hypercortisolism being an important risk factor for this infection.^{2,3}

Clinical manifestations are frequently deceptive, ranging from an insignificant lesion to multiple inoculation sites.^{2,4} Even though there are no guidelines for the treatment of cutaneous alternariosis, surgical excision alone or in combination with systemic antifungal treatment results in cure of the infection in most cases.⁵

In this report we describe two clinically different cases of cutaneous alternariosis: one patient chronically treated with corticosteroids and azathioprine and another patient treated solely with prolonged corticosteroid therapy. In the end, a brief review of published cases in Portuguese patients is carried out.

CASE REPORTS

Case 1

A 61-year-old woman was observed in the Dermatology department for slowly growing asymptomatic cutaneous lesions on her extremities over the previous year. Physical examination revealed firm and well-defined erythematous-violaceous nodules covered with central hematic crust located on the right forearm in a sporotrichoid distribution (Fig. 1) and solitary nodules on the left elbow and right ankle. The patient resided in rural area and reported occasional gardening, but denied history of preceding local trauma.

The patient's previous medical history included myasthenia gravis diagnosed two years before and treated with pyridostigmine 240 mg/day, prednisolone 20 mg/day, and azathioprine 100 mg/day.

Given the clinical picture presented, deep fungal or mycobacterial infection was suspected. Diagnostic tests, including blood and urine cultures, HIV, HBV, HCV serologies, chest x-ray, and abdominal ultrasound did not show any evidence of other foci of disease.

We performed two skin biopsies for histopathological examination and for culture. Histological sections of the biopsy specimen showed epidermal hyperplasia, dermal polymorphic infiltrate with histiocytes and granuloma formation. Periodic acid-Schiff (PAS) and Grocott stains showed hyphae and oval spore-like structures (Fig. 2). Cultures of cutaneous biopsy grew *Alternaria sp.*, later identified by polymerase chain reaction (PCR) as *Alternaria infectoria*.

The patient initiated itraconazole 200 mg/day along with corticosteroid tapering, and continued azathioprine 100 mg/day with controlled myasthenic symptoms. Two large nodules were concomitantly treated with cryosurgery. After six months of oral anti-fungal treatment, the lesions were completely healed, and no relapses were observed during a two-year follow-up.

Recebido: 25 de janeiro de 2020 - Aceite: 22 de maio de 2020 - First published: 12 de outubro de 2020 - Online issue published: 02 de novembro de 2021 Copyright © Ordem dos Médicos 2021



CASO CLINICO

^{1.} Department of Dermatology. Centro Hospitalar de Leiria. Leiria. Portugal.

Autor correspondente: Katarína Kieselová. katarinakieselova@gmail.com

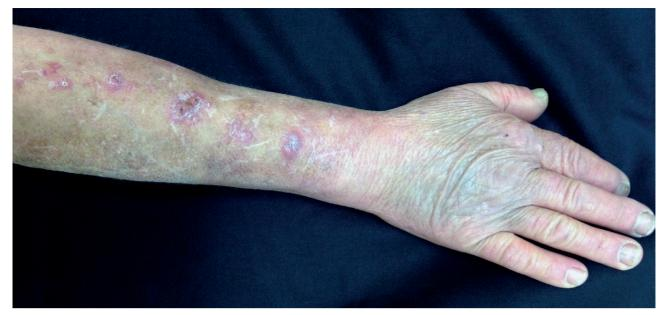

Figure 1 – Alternaria infectoria skin infection. Erythematous nodules in a sporotrichoid distribution on the dorsal aspect of the right forearm.

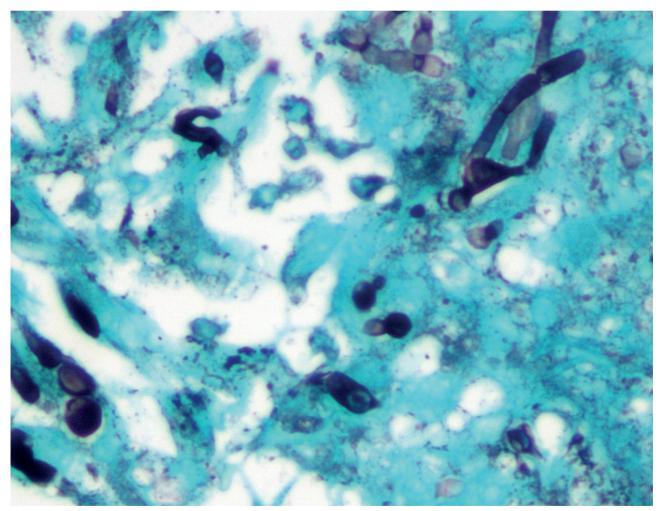

Figure 2 – Histopathology examination using Grocott methenamine silver stain highlights fungal hyphae and oval spore-like structures

Case 2

A 79-year-old woman, with medical history of endometrial adenocarcinoma in remission (having underwent surgery and radiotherapy four years before) and degenerative axial changes, treated with methylprednisolone 16 mg/day for more than one year and buprenorphine 35 mcg/hour

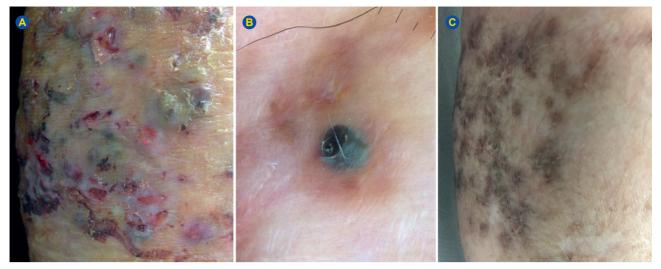

Figure 3 – Cutaneous Alternaria infectoria infection. (A) Plaque consisting of multiple erythematous brown papules and nodules on the lateral aspect of the right leg. (B) Dermatoscopy (10x magnification) reveals dark brown to gray pigment surrounded by irregularly shaped red patches with blurred borders. (C) Residual post-inflammatory hyperpigmentation after 6 months of treatment.

transdermal patch, presented to an urgent dermatology consultation with an asymptomatic but slowly progressing plaque on the lateral aspect of the right leg (Fig. 3A). Clinical observation of the lesion revealed small erythematousbrown papules and nodules with spontaneous haematopurulent exudation. Dermatoscopy of the inflammatory papules unveiled dark brown to grey pigment surrounded by irregularly shaped red patches with blurred borders (Fig. 3B).

Skin biopsy was performed along with the collection of purulent material for microbiological examination. The histopathologic examination showed septate hyphae in a granulomatous dermal infiltrate. Mycological culture isolated a dematiaceous fungus, *Alternaria* species. The *Alternaria infectoria* diagnosis was made by PCR.

The patient initiated itraconazole 200 mg/day and the analgesic therapy was adjusted in order to slowly decrease the dose of methylprednisolone. After six months of treatment, complete recovery was observed, leaving residual postinflammatory hyperpigmentation (Fig. 3C), with no relapses.

DISCUSSION

Alternaria is a very common, ubiquitous fungus with a worldwide distribution, linked to hypersensitivity reactions mainly in asthma patients and to several human infectious diseases, e.g. paranasal sinusitis, ocular, cutaneous and subcutaneous infections in immunocompromised patients. Interestingly, most of the cases of cutaneous alternariosis are being reported from Europe, mainly from Mediterranean countries.³

In Portugal, to date, 17 cases were reported, in addition to two cases presented in this report (Table 1). In our review, 12 males and seven females were included, with ages ranging from 43 to 79 years old. According to the review, 84% of cases (16/19) were solid organ transplant recipients on multiple immunosuppressive agents including glucocorticoids, tacrolimus, azathioprine, cyclosporine and mycophenolate mofetil. The altered cell-mediated immunity and reduction of intraepithelial antigen-presenting Langerhans cells significantly contribute to increased risk of opportunistic fungal infections in these patients.⁶ Two cases were non-recipient transplant patients and were linked solely to chronic corticosteroid treatment. In addition to immunosuppression induced by glucocorticoids, cutaneous atrophy and fragility caused by this treatment represent an important cofactor permitting direct inoculation from the environment.⁷

The clinical picture is non-specific and varies from patient to patient, as shown in the presented cases. The lesions generally appear on exposed areas of the extremities as solitary or grouped papules or papule-nodules that evolve into ulcers and erythematous infiltrating patches.^{2,4} Dermatoscopy of the lesions reflects the presence of melanin in the fungal wall and may serve as an useful tool to identify dematiaceous fungi and distinguish them from other infectious agents.

Alternaria is present in the environment and frequently occurs as a laboratory contaminant. Therefore, the diagnosis must be based on isolation in culture and concomitant demonstration of fungal structures in tissues. More recently, the use of molecular techniques has facilitated the identification of different *Alternaria spp.*^{3,7,8} In the Portuguese series of patients, *Alternaria alternata* was the most frequent causative agent (52%), followed by *Alternaria infectoria* (42%), including one case of mixed infection.⁹ *Alternaria chartarum* was diagnosed only in one patient.¹⁰

Treatment of cutaneous alternariosis remains nonstandardized since no clinical trials have been performed to date. If possible, reduction of immunosuppression is indicated and can be effective in the treatment.¹¹ Among systemic antifungal drugs, itraconazole is the most commonly used treatment. In our review, itraconazole was used in 80% of patients, either alone or in combination with surgical techniques, such as conventional excision or cryosurgery. Other treatment options include amphotericin B, voriconazole or

	Age	Sex	Associated condition	Initial immunosuppressive regimen	Alternaria spp.	Treatment
MR. Vieira <i>et al</i> (1998) ¹²	43	F	Renal transplant	Pred + CyA	A. alternata	Excision + Amphotericin B
S. Magina <i>et al</i> (2000) ¹⁰	63	F	Renal transplant	Methylpred + Aza + CyA	A. chartarum	Itraconazole
R. Vieira <i>et al</i> (2006) ¹¹	67	Μ	Liver transplant	Pred + Tacr + MFM	A. infectoria	↓ Immunosuppressive treatment
J. Gomes <i>et al</i> (2011) ⁷	76	F	Prolonged CT treatment after neurosurgery	Methylpred	A. alternata	Voriconazole
D. Cunha <i>et al</i> (2012)⁴	53	Μ	Renal transplant	Pred + Tacr + MFM	A. infectoria	Itraconazole
L. Lopes <i>et al</i> (2013)⁵	61	Μ	Renal transplant	Pred + Tacr	A. infectoria	Itraconazole
	63	Μ	Renal transplant	Pred + CyA	A. infectoria	Cryosurgery + Posaconazole
	56	Μ	Renal transplant	Pred + Tacr + MFM	A. infectoria	Excision + Itraconazole
I. Coutinho <i>et al</i> (2014) ⁸	65	Μ	Renal transplant	Pred + Tacr + MFM	A. alternata	Excision + Itraconazole
(2014)	59	Μ	Renal transplant	Pred + Tacr + MFM	A. alternata	Excision + Amphotericin B + Itraconazole
	56	Μ	Renal transplant	Pred + Tacr	A. alternata	Cryosurgery + Amphotericin B + Itraconazole
	56	F	Renal transplant	Pred + Tacr	A. alternata	Cryosurgery + Itraconazole
	61	Μ	Renal transplant	Pred + Tacr + MFM	A. alternata	Excision/Cryosurgery + Itraconazole
	48	Μ	Renal transplant	Pred + Tacr + MFM	A. alternata	Excision + Itraconazole
	64	Μ	Renal transplant	Pred + Tacr + MFM	A. alternata	Cryosurgery + Itraconazole
	63	F	-	-	A. alternata	Cryosurgery + Itraconazole
S. Brás <i>et al</i> <i>(</i> 2015 ^{) 9}	65	Μ	Liver transplant	Pred + Tacr + MFM	A. alternata + A. infectoria	Excision + Itraconazole
K. Kieselová <i>et al</i>	61	F	Myasthenia gravis	Pred + Aza	A. infectoria	Cryosurgery + Itraconazole
	79	F	Osteoarticular disorder	Methylpred	A. infectoria	Itraconazole

Table 1 – Epidemiological and clinical data of all published cases of cutaneous alternariosis in Portuguese patients, including	the two
patients in this case report	

CT: corticosteroid treatment; Pred: prednisone; Tacr: tacrolimus; Aza: azathioprine; MFM: mycophenolate mofetil; CyA: cyclosporine A

posaconazole.5,7,8,12

The present work underlines the importance of recognizing this rare condition, knowing that the infection may be frequently underdiagnosed, as the appearance of lesions non-specific and may resolve after reduction or cessation of immunosuppressive treatment. Infections by phaeohyphomycoses should be considered in the differential diagnosis of all chronic skin lesions in patients who have underwent organ transplant or patients with other conditions which require prolonged corticosteroid or another immunosuppressive treatment.

AUTHORS CONTRIBUTION

KK: Clinical evaluation, diagnosis and treatment of the

patients whose cases are described in the paper. Draft of the manuscript.

TG: Literature research, acquisition of published data related to other described cases.

FS: Clinical evaluation, diagnosis and treatment of the patients whose cases are described in the paper. Critical review of the manuscript.

HM: Literature research, critical review of the manuscript.

ACKNOWLEDGEMENTS

We thank Maria Fernanda Cunha and Cristina Amado (Pathology Department, Centro Hospitalar de Leiria) for the histopathological examination of the skin biopsies.

PROTECTION OF HUMANS AND ANIMALS

The authors declare that the procedures were followed according to the regulations established by the Clinical Research and Ethics Committee and to the Helsinki Declaration of the World Medical Association published in 2013.

DATA CONFIDENTIALITY

The authors declare having followed the protocols in use at their working center regarding patients' data publication.

REFERENCES

- Gallelli B, Viviani M, Nebuloni M, Marzano A, Pozzi C, Messa P, et al. Skin infection due to *Alternaria* species in kidney allograft recipients: Report of a new case and review of the literature. J Nephrol. 2006;19:668–72.
- Aragón-Miguel R, Calleja-Algarra A, Morales-Raya C, López-Medrano F, Pérez-Ayala A, Rodríguez-Peralto J. Alternaria infectoria skin infection in a renal transplant recipient: an emerging phaeohyphomycosis of occidental countries? Int J Dermatol. 2017;56:e153-5.
- Pastor F, Guarro J. Alternaria infections: laboratory diagnosis and relevant clinical features. Clin Microbiol Infect. 2008;14:734-46.
- Cunha D, Amaro C, Vieira M, Martins M, Maduro A, Inácio J, et al. Phaeohyphomycosis caused by alternaria infectoria presenting as multiple vegetating lesions in a renal transplant patient. Rev Iberoam Micol. 2012;29:44-6.
- Lopes L, Borges-Costa J, Soares-Almeida L, Filipe P, Neves F, Santana A, et al. Cutaneous alternariosis caused by Alternaria infectoria: three cases in kidney transplant patients. Healthcare. 2013;1:100–6.
- Haridasan S, Parameswaran S, Bheemanathi SH, Chandrasekhar L, Suseela BB, Singh R, et al. Subcutaneous phaeohyphomycosis in

PATIENT CONSENT

Obtained.

CONFLITS OF INTEREST

The authors declare that there are no conflicts of interest.

FUNDING SOURCES

No subsidies or grants contributed to this work.

kidney transplant recipients: a series of seven cases. Transpl Infect Dis. 2017;19.

- Gomes J, Vilarinho C, Duarte M, Brito C. Cutaneous phaeohyphomycosis caused by Alternaria alternata unresponsive to itraconazole treatment. Case Rep Dermatol Med. 2011;2011:385803.
- Coutinho I, Teixeira V, Gameiro A, Santiago F, Rodrigues L, Tomé R, et al. Cutaneous alternariosis--a case series of an increasing phaeohyphomycosis. J Eur Acad Dermatol Venereol. 2015;29:2053-4.
- Brás S, Sabino R, Laureano A, Simões H, Fernandes C, Marques-Pinto G, et al. Cutaneous infection by different Alternaria species in a liver transplant recipient. Med Mycol Case Rep. 2015;29;8:1-4.
- Magina S, Lisboa C, Santos P, Oliveira G, Lopes J, Rocha M, et al. Cutaneous alternariosis by Alternaria chartarum in a renal transplanted patient. Br J Dermatol. 2000;142:1261–2.
- 11. Vieira R, Veloso J, Afonso A, Rodrigues A. Cutaneous alternariosis in a liver transplant recipient. Rev Iberoam Micol. 2006;23:107–9.
- Vieira MR, Martins ML, Afonso A, Rego F, Cardoso J. Cutaneous alternariosis. Rev Iberoam Micol. 1998;15:97-95.

Non-Secretory Multiple Myeloma with Patchy Marrow Involvement and Aberrant Cytokeratin Expression



Mieloma Múltiplo Não-Secretor Com Envolvimento "Patchy" da Medula Óssea e Expressão Aberrante de Citoqueratinas

Miguel SILVA 21, Joana MARTINS², João PINTO³, Teresina AMARO³ Acta Med Port 2021 Nov;34(11):778-781 • <u>https://doi.org/10.20344/amp.13235</u>

ABSTRACT

Non-secretory multiple myeloma is a rare form of the disease that presents a diagnostic challenge. A 69-year-old woman presented to the emergency department with a pathological fracture of the right clavicle, along with a history of asthenia and middle back pain in the preceding three months. Workup revealed multiple focal lytic bone lesions in the clavicles, ribs, skull and thoracic- lumbar-sacral spine, without evidence of anemia, hypercalcemia or renal failure, with no abnormal immunofixation in the serum or urine and with normal serum free light chain ratios. The Iliac crest bone marrow aspiration and biopsy revealed a scarcely involved marrow, However, biopsy of one of the focal bone lesions revealed a hypercellular bone marrow with phenotypically abnormal plasmocytes, along with an intriguing, albeit aberrant, cytokeratin expression. Non-secretory multiple myeloma is in itself a rare diagnosis. However, the combination of a patchy marrow involvement and aberrant cytokeratin expression makes this a noteworthy presentation.

RESUMO

O mieloma múltiplo não-secretor é uma forma rara da doença e um desafio diagnóstico. Uma mulher de 69 anos recorreu ao serviço de urgência com uma fratura patológica da clavícula direita e uma história de astenia e dorsalgia com três meses de evolução. A

- 1. Serviço de Medicina Interna. Hospital Pedro Hispano. Unidade Local de Saúde de Matosinhos. Matosinhos. Portuga
- 2. Servico de Hematologia. Hospital Pedro Hispano. Unidade Local de Saúde de Matosinhos. Matosinhos. Portugal
- 3. Servico de Anatomia Patológica, Hospital Pedro Hispano, Unidade Local de Saúde de Matosinhos, Matosinhos, Portugal,
- Autor correspondente: Miguel Silva. leuguimerius@gmail.com

Recebido: 08 de dezembro de 2019 - Aceite: 01 de junho de 2020 - First published: 08 de setembro de 2021 - Online issue published: 02 de novembro de 2021

