Catatonia in Anti-N-Methyl-D-Aspartate (NMDA) Receptor Encephalitis Misdiagnosed as Schizophrenia

Catatonia em Encefalite Anti-Receptor N-Metil-D--Aspartato (NMDA) Confundida com Esquizofrenia



André PONTE 2020 Mar; 33(3):208-211 • https://doi.org/10.20344/amp.11077

ABSTRACT

Anti-N-Mmethyl-D-aspartate receptor encephalitis is an autoimmune disease of the central nervous system with prominent neurologic and psychiatric features. Symptoms appear progressively and sometimes with an exclusively psychiatric initial presentation. The patient's evaluation should be meticulous, and we should use all the diagnostic tests required for the exclusion of entities that can mimic this disease. We report the diagnostic investigation of a case of anti-N-methyl-D-aspartate receptor encephalitis in a patient with a previous diagnosis of schizophrenia with poor response to antipsychotics. The aim of this case report is to highlight the importance of close surveillance for neuropsychiatric symptoms, especially catatonia, and to recognize autoimmune encephalitis in the differential diagnosis of psychotic disorders with neurological symptoms and resistance or intolerance to antipsychotics. A prompt diagnosis will contribute to a faster onset of therapy and an overall improvement in prognosis.

Keywords: Anti-N-Methyl-D-Aspartate Receptor Encephalitis; Catatonia; Psychosis; Schizophrenia

RESUMO

A encefalite anti-receptor N-metil-D-aspartato é uma doença auto-imune do sistema nervoso central com características neurológicas e psiquiátricas proeminentes. Os sintomas surgem progressivamente e por vezes com uma apresentação inicial exclusivamente psiquiátrica. A avaliação do doente deve ser meticulosa e devem ser realizados todos os meios complementares de diagnóstico necessários à exclusão das entidades que podem mimetizar aquela patologia. Apresenta-se a evolução diagnóstica de um caso de encefalite anti-receptor N-metil-D-aspartato num doente com diagnóstico prévio de esquizofrenia sem resposta à terapêutica anti-psicótica. Pretende-se com este caso realçar a importância de uma vigilância apertada para sintomas neuropsiquiátricos, especialmente no caso de catatonia, e de ter em consideração as encefalites auto-imunes no diagnóstico diferencial de quadros psicóticos associados a sintomas neurológicos e resistência ou intolerância a anti-psicóticos. Um diagnóstico célere contribuirá para a instituição de terapêutica atempadamente e uma melhoria global do prognóstico.

Palavras-chave: Catatonia; Encefalite Antirreceptor de N-Metil-D-Aspartato; Esquizofrenia; Psicose

INTRODUCTION

Anti-N-methyl-D-aspartate receptor (anti-NMDAR) encephalitis is a treatable autoimmune disease of the central nervous system with prominent neuropsychiatric features. Patients develop progressive symptoms ranging from memory deficits, seizures and psychosis, to autonomic and breathing instability and potentially lethal catatonia. As patients with anti-NMDAR encephalitis are often initially evaluated by psychiatrists, it is very important that all clinicians are aware of this clinical entity when attending to patients with psychotic disorders. We report the diagnostic investigation of a case of anti-NMDAR encephalitis in a catatonic patient with poor response to antipsychotics and benzodiazepines and a previous diagnosis of schizophrenia.

CASE REPORT

A 27-year-old white male was diagnosed with schizophrenia after a clinical presentation of loosely structured persecutory delusions and auditory hallucinations. One year later, he was lost to follow-up, but was apparently asymptomatic and was not taking any medication.

Six years later, the patient made three visits to the

Emergency department in a single week with persistent headaches, nausea and vomiting. Two brain computed tomography (CT) scans showed no changes and he was discharged with symptomatic treatment. Three days later, he presented auditory hallucinations, persecutory delusions, insomnia and psychomotor agitation. His urine toxicology was positive for cannabinoids, without other relevant laboratory findings. He had a background of drug abuse but there was no other personal or family history.

He was admitted to our psychiatric ward with the diagnostic hypothesis of substance-induced psychosis versus schizophrenia. He started treatment with haloperidol and began to manifest fluctuating catatonic symptoms with periods of adequate behavior alternating with mutism, negativism and rigidity with waxy flexibility (the patient's limbs retained their position for a sustained period after the examiner moved them, even in strange uncomfortable positions). The neurologic examination revealed reduction in speech volume and slowness of speech, generalized rigidity with dorsal and cervical dystonia (in sustained flexion) and limb waxy flexibility. Neuroleptics were discontinued to

Recebido: 16 de julho de 2018 - Aceite: 10 de abril de 2019 | Copyright © Ordem dos Médicos 2019



^{1.} Hospital Júlio de Matos. Centro Hospitalar Psiquiátrico de Lisboa. Lisboa. Portugal.

^{2.} Clínica Universitária de Psiquiatria e Psicologia Médica. Faculdade de Medicina. Universidade de Lisboa. Lisboa. Portugal.

^{3.} Hospital Santo António dos Capuchos. Centro Hospitalar Lisboa Central. Lisboa. Portugal.

 $[\] oxtimes$ Autor correspondente: André Ponte. andredbponte@gmail.com

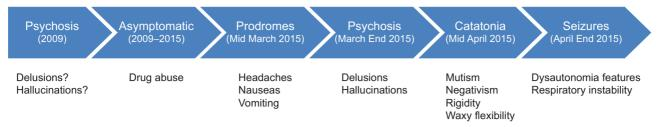

Figure 1 – Progression of neuropsychiatric symptoms in our patient

avoid neuroleptic malignant syndrome, and lorazepam was introduced, without success. There was a clinical deterioration with dysautonomic features, respiratory instability and generalized tonic-clonic seizure (Fig. 1). Post-ictal observation revealed bilateral eye and limb myoclonus. Repeated electroencephalography (EEG) revealed diffuse theta-delta slowing (Fig. 2) and a brief electrographic seizure (Fig. 3). Cerebrospinal fluid (CSF) showed only mild lymphocytic pleocytosis.

The patient was transferred to a Neurology ward with the diagnostic hypothesis of encephalitis of unknown aetiology. A new CSF test showed normal cytochemistry and was negative for neurotropic viruses. The brain magnetic resonance imaging (Fig. 4) scan showed a right fronto-opercular and temporal anterior lesion compatible with head trauma in probable relation with unattended epileptic seizures during hospitalization in the psychiatric ward. Infections were excluded and an autoimmune study was performed: antinuclear antibodies (ANA) and anti-ganglioside, anti-sulfatide, anti-neuronal, anti-myelin-associated glycoprotein (anti-MAG), anti-glutamic acid decarboxylase (anti-GAD), anticontactin-associated protein-like 2 (anti-CASPR2), antivoltage-gated potassium channel (anti-VGKC) complex and anti-NMDAR antibodies. The CT scan of the cervical spine, chest, abdomen and pelvis scan, scrotal ultrasound, dermatologic and cavum examinations were all normal so an occult neoplasm was excluded.

Treatment with valproic acid, quetiapine and lorazepam in high doses showed some clinical improvement.

One month later, positive anti-NMDAR antibodies were detected in the CSF and the diagnosis of anti-NMDAR encephalitis was confirmed. The patient was treated for five days with high-dose intravenous (IV) corticosteroids (methylprednisolone 1 g/day) followed by five more days of IV immunoglobulins (0.4 g/kg/day). He continued treatment with oral prednisolone 60 mg/day (20 days), then switched to a lower dose (50 mg/day for 36 days) and underwent monthly treatments with cyclophosphamide.

Seven months after discharge, the neurological examination revealed bilateral postural tremor with myoclonic jerks and axial and limb rigidity that was more prominent on the left side; the neuropsychological evaluation revealed severe executive and memory deficits and puerile behaviour disturbance; a new brain MRI was performed that showed a partial resolution of the previously described lesions and a new search for anti-NMDAR antibodies in serum and CSF was negative.

Three years after discharge, the patient has a normal neurological examination and showed a clear improvement in repeated neuropsychological assessment, revealing only a mild deficit in working memory and learning ability. Nowadays, he is only taking azathioprine 200 mg/day and

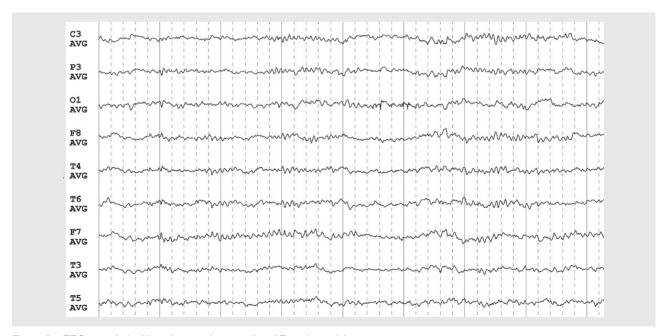

Figure 2 – EEG recorded with patient awake revealing diffuse theta-delta waves

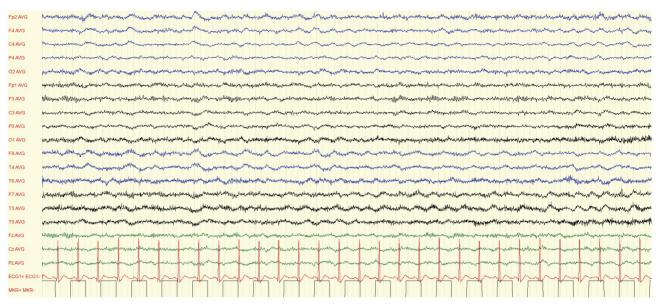

Figure 3 – EEG revealing the beginning of rhythmic electrographic activity in the F7, T3 and T5 leads, interpreted as a brief electrographic seizure. Patient awake with no clinical manifestation.

quetiapine 200 mg/day.

DISCUSSION

Isolated psychiatric episodes can occur as initial onset or relapse of anti-NMDAR encephalitis in about 4% of patients and those with milder presentations do not necessarily progress to more severe multi-symptom disease, despite prolonged periods without treatment.³

In the present case, our patient had a psychotic episode at the age of 27 and although anti-NMDAR antibodies

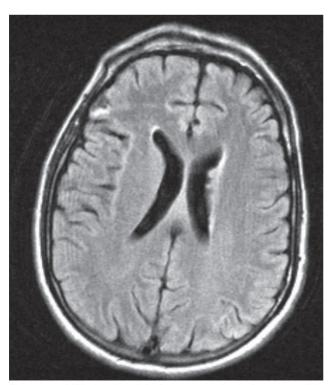

Figure 4 – MRI showing right fronto-opercular lesion compatible with head trauma

were not tested at the time, we propose that his earlier episode may have represented a limited presentation of the anti-NMDA receptor encephalitis, as has been previously described by other authors.⁴

Since evidence suggest that early treatment improves outcomes,⁵ an approach based on conventional clinical assessment⁶ would allow the initiation of preliminary treatment while other studies and comprehensive antibody tests are processed and later used to refine the diagnosis and treatment. We speculate that if we had followed this approach a better outcome could have been attained.

A pattern that may start with a flu-like prodrome, followed by psychiatric symptoms, seizures and movement disorders and autonomic instability later, along with resistance or intolerance to antipsychotics, should always raise the suspicion of autoimmune encephalitis. We hope that this case highlights the importance of close surveillance for neuropsychiatric symptoms.

On the other hand, although only a minority of patients with psychosis are anti-NMDA receptor antibody positive, it remains to be established whether this subset of patients differs from antibody-negative patients in terms of underlying disease and response to antipsychotic treatment. The anti-NMDA receptors are a new piece in the puzzle of schizophrenia, and more research is needed in order to clarify it.

All patients presenting with catatonic symptoms, even with a psychiatric or drug abuse history, deserve a careful examination to discard an eventual neurological cause.

PROTECTION OF HUMANS AND ANIMALS

The authors declare that the procedures were followed according to the regulations established by the Clinical Research and Ethics Committee and to the Helsinki Declaration of the World Medical Association.

DATA CONFIDENTIALITY

The authors declare having followed the protocols in use at their working center regarding patients' data publication.

PATIENT CONSENT

Obtained.

CONFLICTS OF INTEREST

All authors report no conflict of interest.

FUNDING SOURCES

No funding was necessary.

REFERENCES

- Dalmau J, Lancaster E, Martinez-Hernandez E, Rosenfeld MR, Balice-Gordon R. Clinical experience and laboratory investigations in patients with anti-NMDAR encephalitis. Lancet Neurol. 2011;10:63–74.
- Kayser MS, Dalmau J. Anti-NMDA receptor encephalitis, autoimmunity, and psychosis. Schizophr Res. 2016;176:36–40.
- Kayser MS, Titulaer MJ, Gresa-Arribas N, Dalmau J. Frequency and characteristics of isolated psychiatric episodes in anti–N-methyl-daspartate receptor encephalitis. JAMA Neurol. 2013;70:1133–9.
- Conroy MA, Finch T, Levin TT, Merkler AE, Safdieh J, Samuels S, et al. Chronic schizophrenia later diagnosed with anti-NMDA receptor encephalitis: case report and review of the literature. Clin Schizophr Relat Psychoses. 2018;11:201–4.
- Byrne S, Walsh C, Hacohen Y, Muscal E, Jankovic J, Stocco A, et al. Earlier treatment of NMDAR antibody encephalitis in children results in a better outcome. Neurol Neuroimmunol Neuroinflamm. 2015;2:e130.
- Graus F, Titulaer MJ, Balu R, Benseler S, Bien CB, Cellucci T, et al. A clinical approach to diagnosis of autoimmune encephalitis. Lancet Neurol. 2016;15:391–404.
- Pollak TA, McCormack R, Peakman M, Nicholson TR, David AS. Prevalence of anti-N-methyl-D-aspartate (NMDA) receptor [corrected] antibodies in patients with schizophrenia and related psychoses: a systematic review and meta-analysis. Psychol Med. 2014;44:2475–87.
- 8. Teixeira AL, Rocha NP, Zhang X. Anti-NMDAR antibodies as a new piece in schizophrenia's puzzle. Future Sci OA. 2017;3:FSO178.